تكوّن العين eye :

تكوّن الكأس البصرية optic cup :

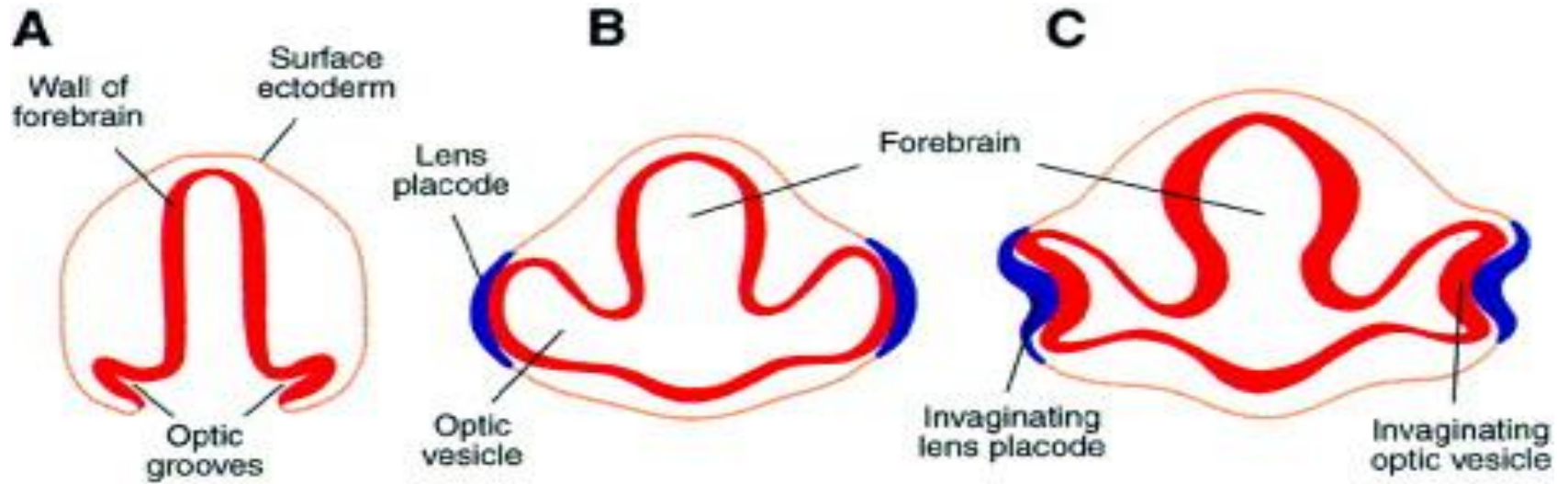

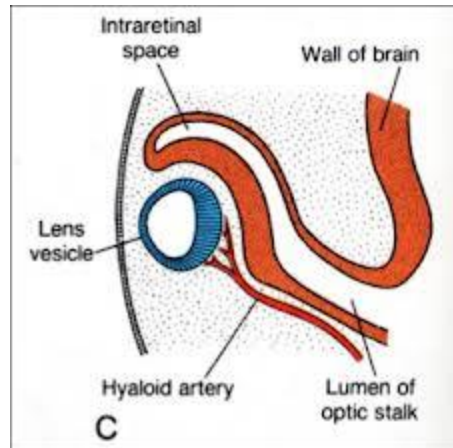

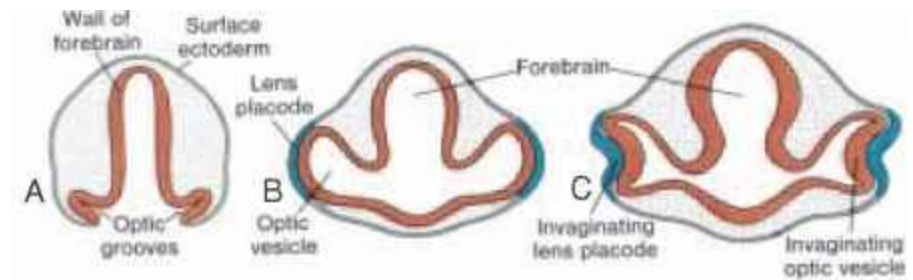

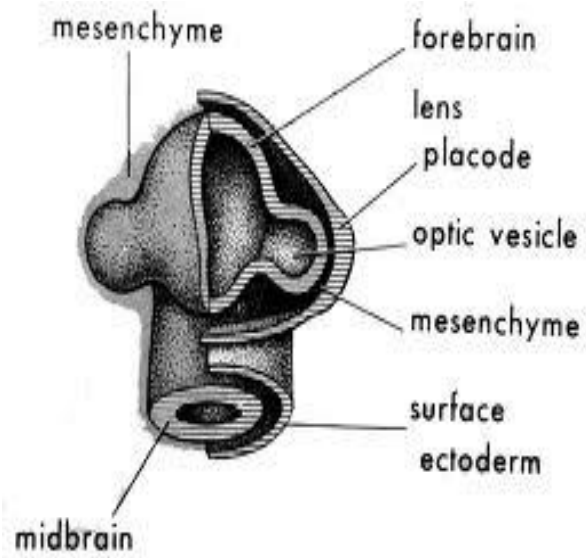

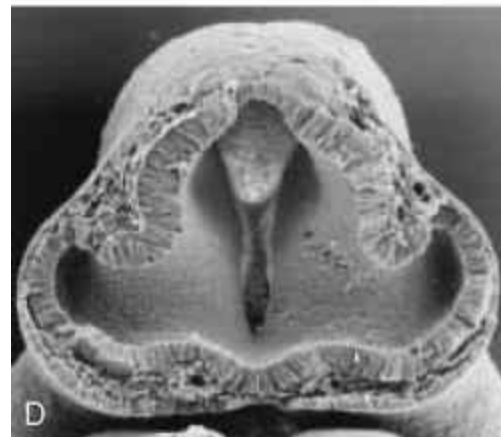

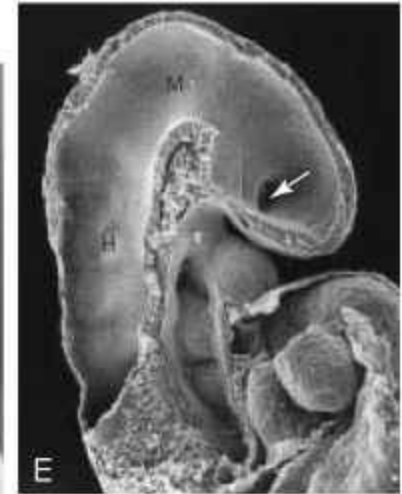

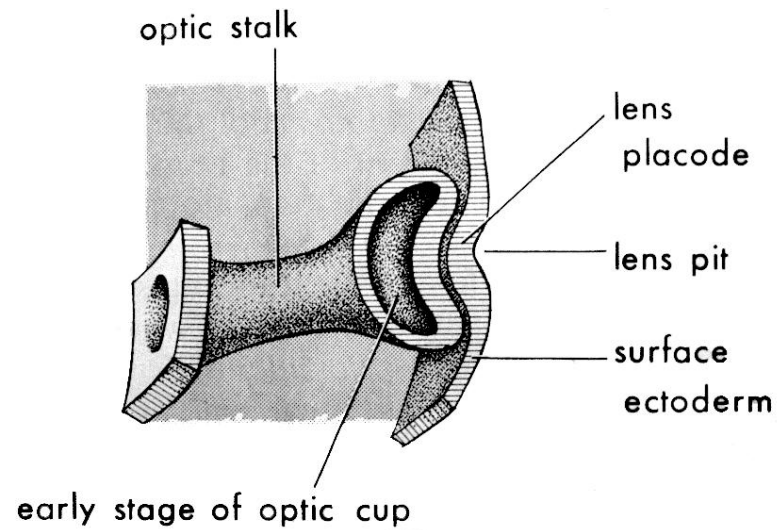

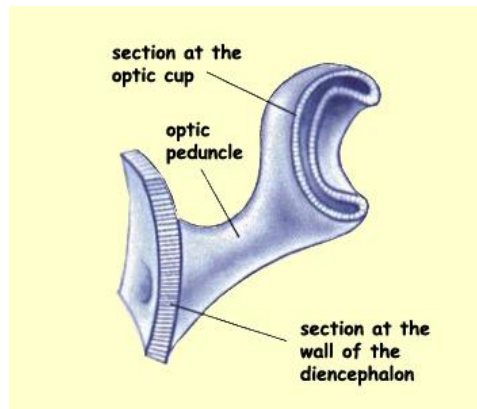

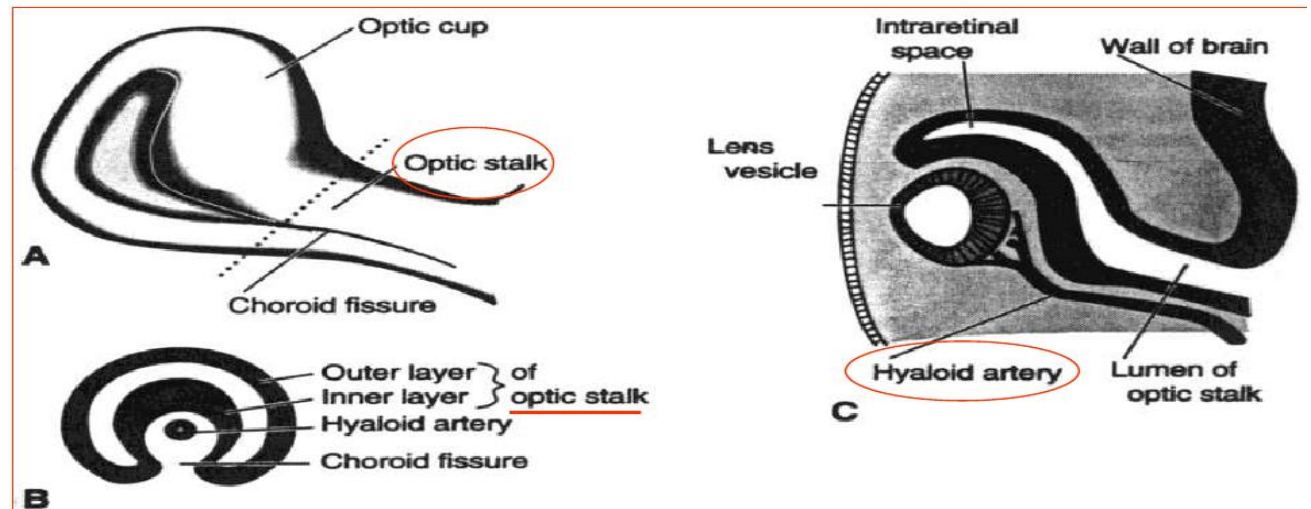

2 - تكّون الشبكية retina :



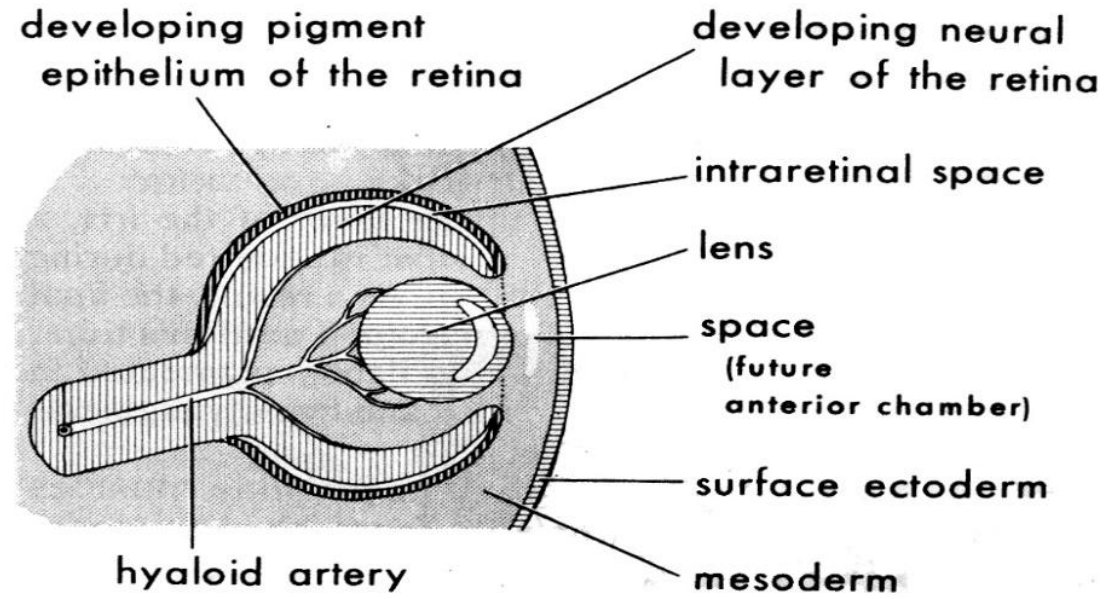

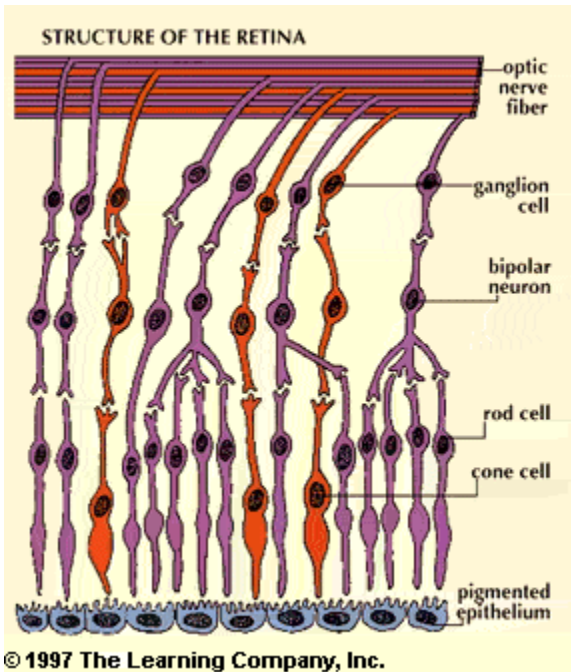

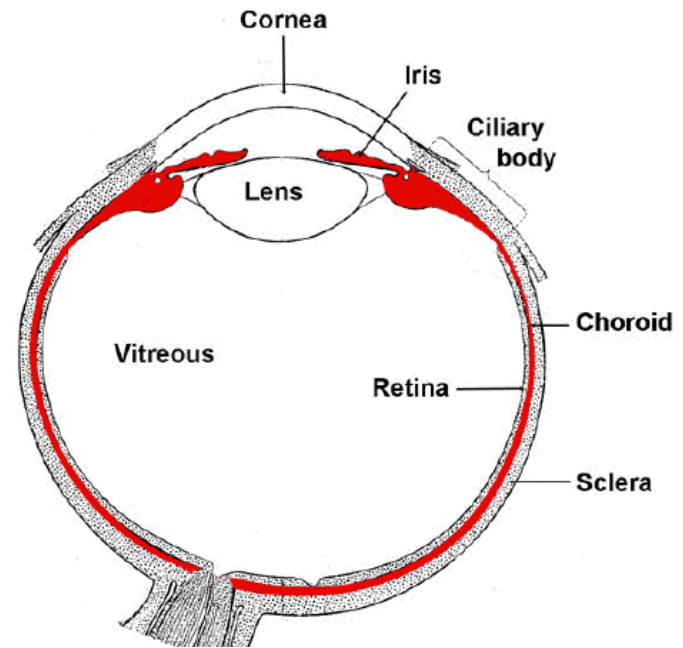

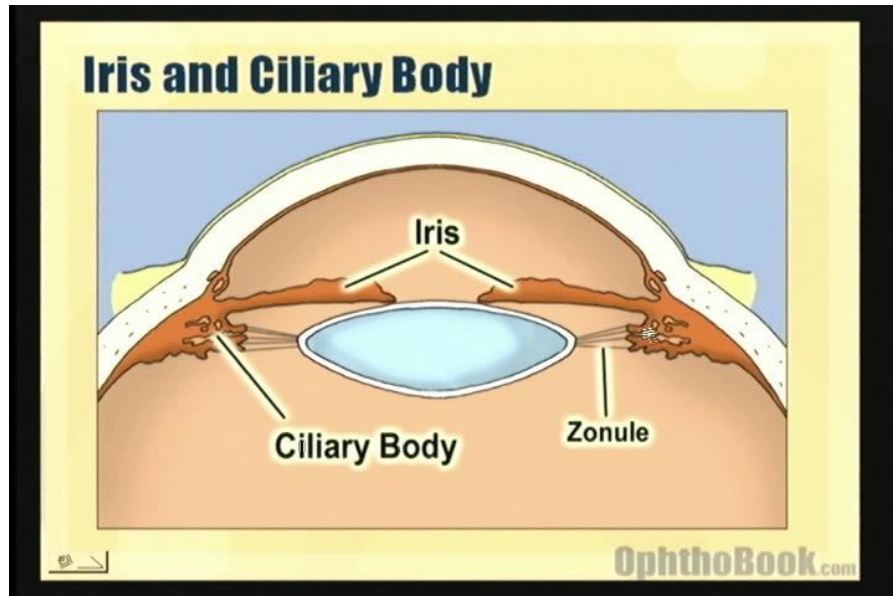

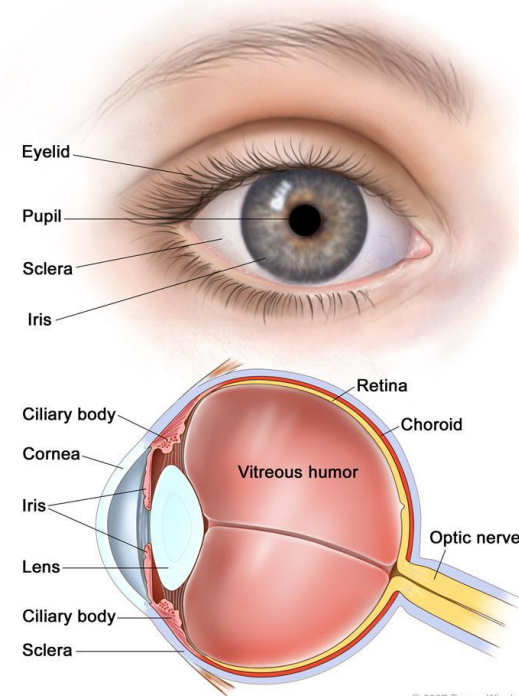

تكوين الجسم الهدبي :ciliary body

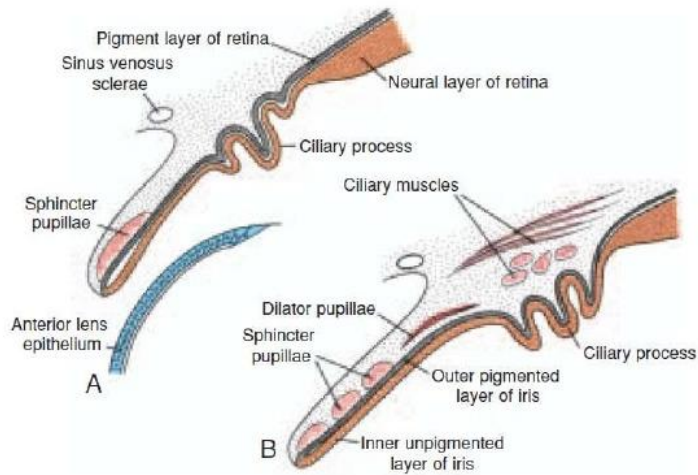

Development of the iris and ciliary body. The rim of the optic cup is covered by mesenchyme, in which the sphincter and dilator pupillae develop from the underlying ectoderm

تكوين القرنية Iris:



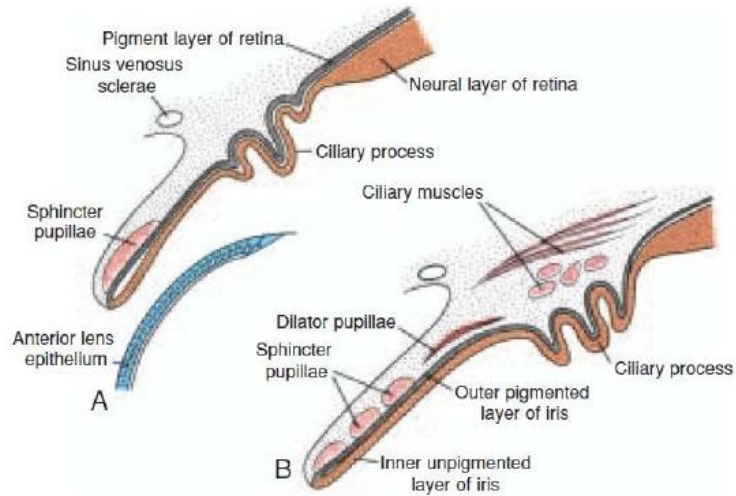

Development of sclera, choroid, ciliary body, and iris.



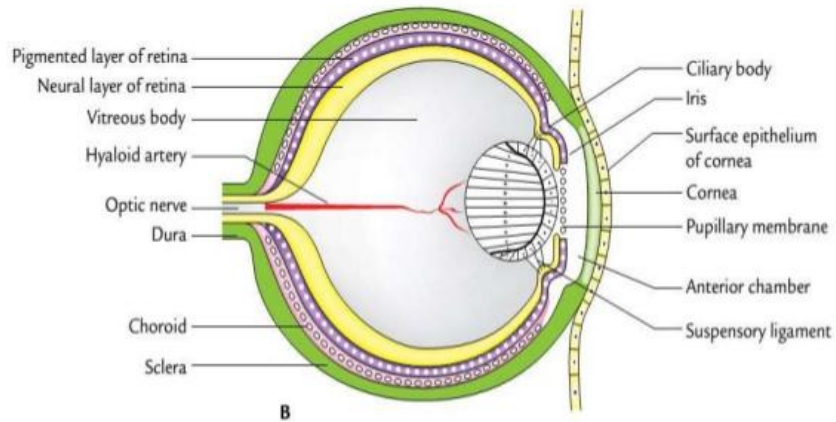

تكوين حجرتا العين والقرنية eye chambers and : cornea



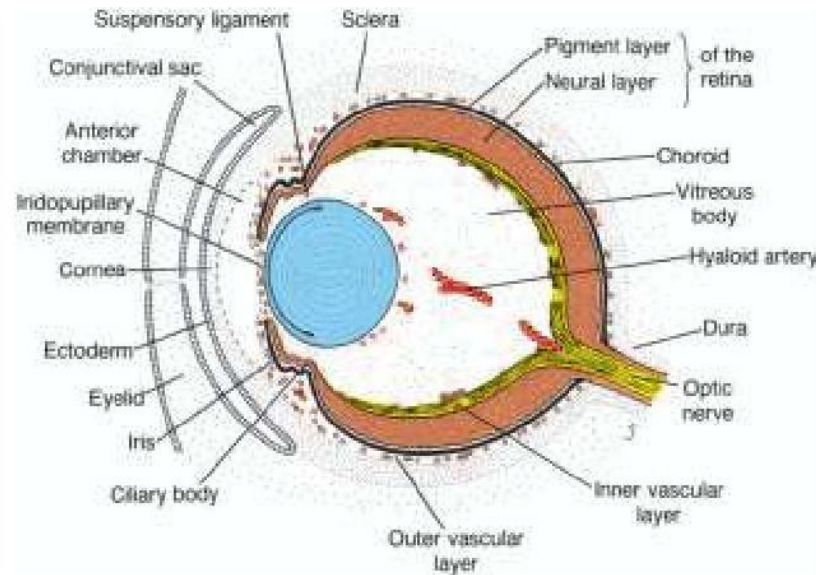

Section through the eye of a 15-week fetus showing the anterior chamber, iridopupillary membrane, inner and outer vascular layers, choroid, and sclera



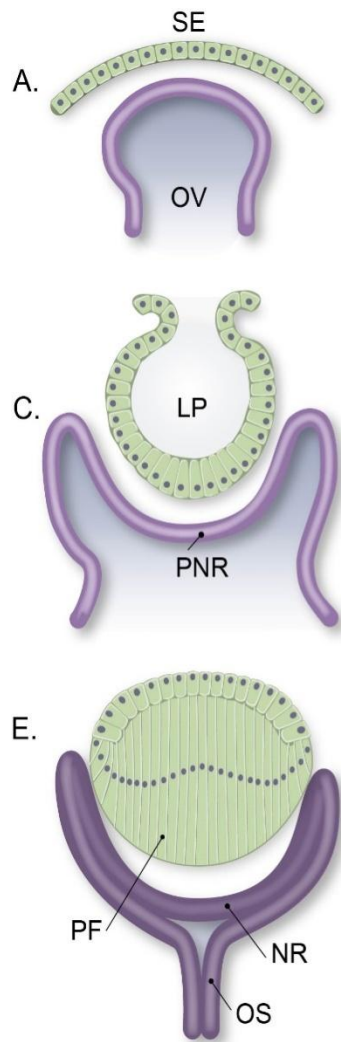

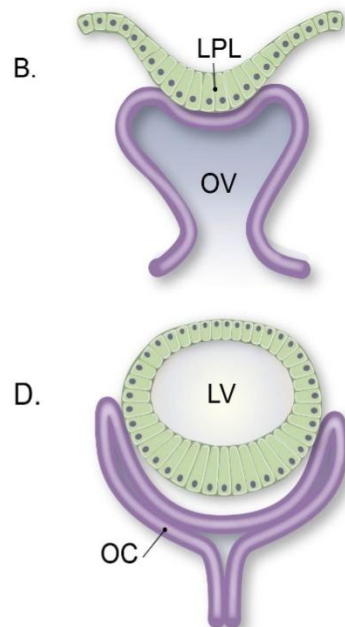

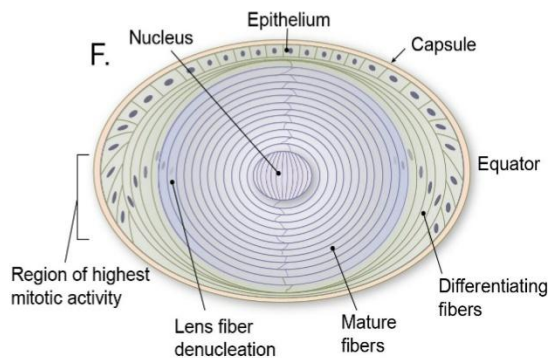

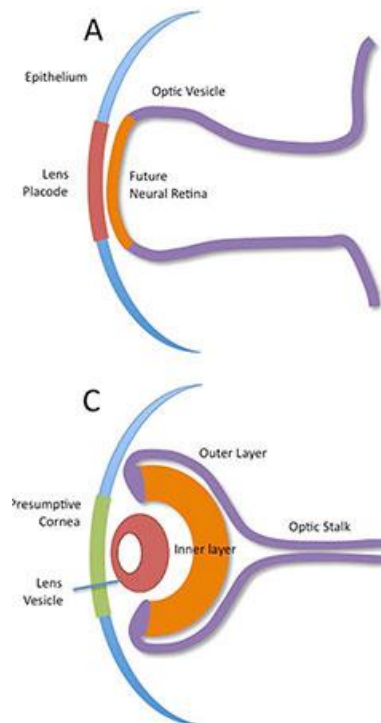

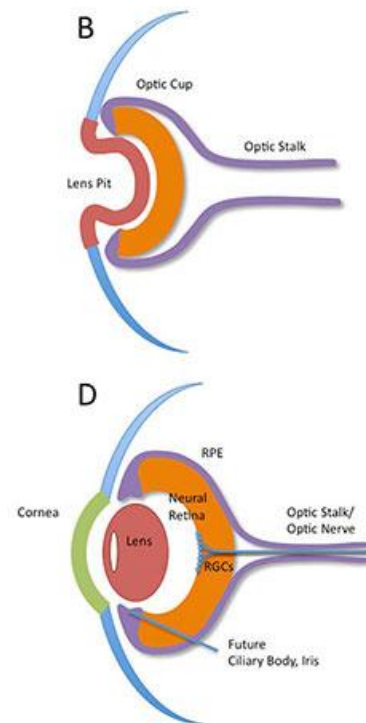

4 - تكون الصلبة والمشيمية : sclera and choroid

